Morphometric Analysis of Appendicular and Spinal Ventral Horn Growth -A Correlative Study in Human Foetuses.

Mohd Salahuddin Ansari¹, Nusra Rahman², Rati Tandon², Nidhi Sharma³, Tarun P Maheshwari⁴, Farah Ghaus⁵, Nafis A Faruqi⁶ ¹Assistant Professor, Department of Anatomy, AIIMS, Rhishikesh. ²Senior Resident, Department of Anatomy, J. N. Medical College, A.M.U., Aligarh. ³Assistant Professor, Department of Anatomy, TMMCRC, Teerthankar Mahaveer University, Moradabad ⁴Assistant Professor, Department of Anatomy, Govt. Doon Medical College, Dehradun. ⁵Associate Professor, Department of Anatomy, J. N. Medical College, A.M.U., Aligarh.

⁶Professor, Department of Anatomy, J. N. Medical College, A.M.U., Aligarh.

Received: April 2016 Accepted: May 2016

Copyright: © the author(s), publisher. It is an open-access article distributed under the terms of the Creative Commons Attribution Non-Commercial License, which permits unrestricted non-commercial use, distribution, and reproduction in any medium, provided the original work is properly cited.

ABSTRACT

Background: Literature showing growth pattern of cervical and lumbar enlargements of spinal cord and the limbs to which they supply and their inter-relationships do not exist in literature in human samples. **Methods:** Spinal cords were dissected out from 30 normal human foetuses of different gestational ages, divided into five equal groups. Mean length of arm, forearm and thigh were determined in each group. Sections obtained from cervical and lumbar enlargements were stained with hematoxylin and eosin to determine mean transverse diameters of their ventral horns in each foetal group. **Results:** Length of the forearm was smaller than that of the arm till third trimester when a relative spurt in growth of forearm was noticed. **Conclusion:** Direct correlation exhibited in growth patterns between transverse diameters of ventral horn of cervical enlargement and forelimb measurements on one hand and that of lumbar enlargement and hind limb parameters on the other hand with a spurt of growth between second and third groups of foetuses.

Keywords: Limb growth, Ventral horn, Histomorphometry, Human foetuses.

INTRODUCTION

Cervical and lumbar enlargements of spinal cord control motor and sensory functions of upper and lower limbs respectively in adult.^[1] Neurons connected to musculature of limbs are located in the lateral group in the ventral horn of these enlargements.^[2] Obviously these neural groups are specifically responsible for aforementioned enlargements. Phenomenon of cephalocaudal gradient in embryo makes the forelimbs to appear earlier than the hind limbs.^[3]

Name & Address of Corresponding Author Dr. Rati Tandon, Senior Resident, Dept of Anatomy, J.N.Medical College, AMU, Aligarh, 202001, India E-mail: rati2011@gmail.com

The hind limbs in spite of late appearance compared to forelimbs in early embryo grow faster to become larger which is well appreciated in postnatal life in human. A correlation is supposed to exist between growth of ventral horns of spinal cord and those of limbs. Foetal anatomy seems to be emerging speciality in recent days due to being indispensable with in utero foetal surgery. The latter is made possible due to development of highly sophisticated surgical instruments and imaging techniques. The early diagnosis of foetal disorders that may be irreversible in the neonate can by means of in utero surgery.^[4] Scientists do agree that in spite of detailed information related to foetal anatomy available in literature, there are enormous facts of the subject yet to be explored.^[5-7] Step in the development of limbs based on simple documented^[8] observations are well but quantitative approach to different parts of developing limbs in developing foetuses is lacking in literatures. The same is true for ventral horns of enlargements of spinal cord directly related to developing limbs. Some earlier correlative studied were performed in developing lower animals. Ghazi and Gholmani studied growth of spinal cord in relation to ventral column in sheep.^[9] Hifry et.al. showed relation between the ventral column and spinal cord in Equus asinus.^[10] Salka did quantitative studies on postnatal growth of spinal cord and ventral column of albino mice.[11] Therefore present information in human foetuses will be unique of its kind. In the present study, we

Annals of International Medical and Dental Research, Vol (2), Issue (4)

have planned to perform quantitative measurements on different parts of both upper and lower limbs and ventral horns of cervical and lumbar enlargements of spinal cord simultaneously in foetuses of different age groups to find out the patterns of their growth. The attempt will also be made to find out correlation between them if any.

MATERIALS AND METHODS

Thirty formalin fixed human foetuses of either sex preserved in the museum of department of anatomy were procured. All the foetuses were devoid of any apparent anomaly. The length of foot from tip of second toe to back of heel, was measured by Streeter's method to determine the gestational age of foetuses.^[12] Foetuses in Groups I, II, III, IV and V were <17 weeks 17-20 weeks, 21-25 weeks, 26-30 weeks and >30 weeks respectively. Permission was sought from Institutional Ethical Committee before considering the human foetuses for research purposes. Length of arm, forearm and thigh were measured with the help of measuring tape.^[13] Reference points for measuring arm were angle of acromion process and lateral epicondyle of humerus. Forearm was measured from lateral epicondyle of humerus to radial styloid process. Length of thigh was considered between anterior superior iliac spine and joint line of knee on medial aspect. Spinal cord was exposed in the vertebral canal by laminectomy starting from sacral hiatus to the posterior arch of atlas on each side of midline. Two mm thick slices of spinal cord were obtained at maximum widths of cervical and lumbar enlargements by cross incisions using sharp knife. Seven-micron thick sections received by wax technique embedding were stained with hematoxylin and eosin. The width of the ventral horn perpendicular to its long axis (transverse diameter) was measured with the help of slide micrometer in both cervical and lumbar enlargements of spinal cord. The measurements of arm and forearm lengths of forelimbs (upper limbs) and ventral horn transverse diameters of cervical enlargements were plotted on the graph to find out their pattern of growths and interrelationships. Graphs were also plotted for measurements of thigh length and transverse diameter of ventral grey horn of lumbar enlargement for the same purpose. Transverse diameters of the ventral horns of cervical and lumbar enlargements were also interrelated by finding out their per cent differences in different groups of foetuses.

Lengths of all the three appendicular regions i.e. arm, forearm and thigh, showed steady growth throughout intrauterine life [Figure 4]. Invariably a spurt of growth was noticed in all said regions between second and third group of foetuses. The readings were minimum, as expected in first group i.e. 32.5 mm, 25.0 mm and 37.8 mm respectively which were raised to maximum in group five foetuses i.e. 64.7 mm, 66.7 mm and 74.5 mm respectively [Table 2]. The striking feature in the said readings was relative lengths of arm and forearm. Length of arm was larger compared to forearm in first three groups but in last two groups due to relative spurt in growth of forearm, the later equaled and then slightly increased in length compared to the arm [Table 2], [Figure 4]. Surprisingly this period coincided with quickening which was known to affect growth of limb bones.

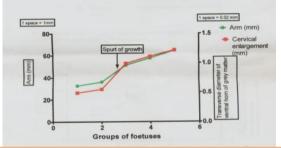

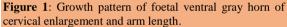

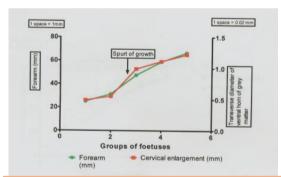

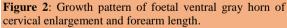



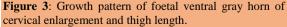

RESULTS & DISCUSSION

Annals of International Medical and Dental Research, Vol (2), Issue (4)

Ansari et al; Morphometric Analysis of Appendicular and Spinal Ventral Horn Growth

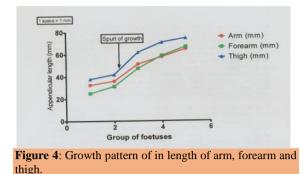

Ventral horns of lumbar enlargement were found to be constantly larger than that of cervical enlargement in all foetal groups [Table 1]. This pattern in the interrelationship was exactly the same as observed between upper and lower limbs lengths [Figure 4]. The graphs plotted for arm length and transverse diameter of ventral horn of grey matter of cervical enlargement [Figure 1], forearm and that of cervical enlargement [Figure 2] and thigh length and lumbar enlargement [Figure 3] further support our aforementioned findings. The most striking result which strongly strengthen this correlation was spurt of growth observed in both ventral horn size and limb length simultaneously between second and third group of foetuses [Figure 1,2,3]. Related work was lacking except following ones, which only indirectly supported our conclusions. Although limb was non functional during intrauterine life, but its spontaneous embryonic activity had been shown to play role in neuron and muscle development.^[15] This indirectly explained the quantitative correlation between muscle and ventral horn. Direct evidence of such finding was established by Clowry et al^[16] who found muscle afferents crossing the dorsal horn in human foetuses of 7.5 weeks of gestation and innervating motor neurons by 9th gestational weeks. By 13th weeks motor neurons were segregated into distinct columns. This investigation contributed towards a time table for the functional development of human motor control.

Table 1: Mean transverse diameter (mm) of ventral horn of grey matter of spinal cord in human Foetuses Groups of Cervical Lumbar Per cent foetuses enlargement enlargement difference 0.49 0.57 Ι 16 Π 0.55 0.74 35 III 0.99 1.05 06

1.28

1.38

15

13

Table 2: Mean lengths (mm) of different regions of limbs in human foetuses

1.11

1.22

IV

ν

Groups of	Arm	Forearm	Thigh
foetuses			
Ι	32.5	25.0	37.8
II	36.0	31.3	41.9
III	51.3	47.4	61.8
IV	57.7	58.5	70.8
V	64.7	66.7	74.5

CONCLUSION

Direct correlation exhibited in growth patterns between transverse diameters of ventral horn of cervical enlargement and forelimb measurements on one hand and that of lumbar enlargement and hind limb parameters on the other hand with a spurt of growth between second and third groups of foetuses.

REFERENCES

- 1. Last RJ. The spinal cord, In Anatomy, Regional and Applied, 6th ed. Churchill Livingstone: 1978. 24.
- Moore KL, Dlley AF and Agur AMR. Contents of vertebral canal, In:Clinically Oriented Anatomy, First South Asian Edition, Volters Kluwer India Pvt. Lio., New Delhi. 2009: 996-506.
- Williams PL, Warwick R, Dyson M and Bannister LH. Embryology, In: Gray's Anatomy, Thirty seventh ed. Churchill Livingstone; Edinburgh, London: 1989. 96-265.
- Demirkan I, Cevik A. In utero foetal surgery. Veteriner Cerrahi Dergisi. 2004;10(1-2):66-74.
- Ghaus F and Faruqi NA. Morphometric analysis of developing maxillary sinuses in human foetuses. Int J Morphol. 2006; 24(3): 303-308.
- Ghaus F and Faruqi NA. Morphometric analysis of infraorbital foramen in human foetuses. Int J Morphol. 2007; 25(2): 301-304.
- Ghaus F and Faruqi NA. Bilateral variations and sexual dimorphism in morphometric analysis of infraorbital groove, canal and foramen in human foetuses. Int J Morphol. 2009; 27(20): 475-480.
- Saddler TW, Skeletal system, In Lanfmann's Medical Embryology, 10th edition, Lippincott Williams and Wilkins, Baltimore, USA. 2006:125-142.
- 9. Ghazi SR, Gholmani S. Allometric growth of the spinal cord in relation to the ventral column during prenatal and postnatal life in the sheep. J Anat. 1994; 185: 427-431.
- Hifry A, Ahmed AK, Amnsour AA. The relation between the vertebral column and spinal cord in Equus asinus. Assiut Vetrinary Medical Journal. 1984;12:3-6.
- 11. Salka FB. Quantitative studies on the post natal growth of the spinal cord and vertebral column of the albino mouse. Journal of Comparative Neurology. 1969;136:237-252.
- 12. Streeter GL. Weight, sitting height, head size, foot length and menstrual age for human embryo. Courtrib Embryo. 1920; 11:143-144.
- Das S. Examination of injuries about individual joints, In: A Manual of Clinical Surgery, Seventh ed. 13, old Mayer's Court, Kolkatta, India: 2008.132-160.
- http://en.wikilooks.org/Human -Physiology/Pregnancy-andbirth, accessed on 17/01/2012.
- http://en.wikipedial.org/wiki/cervical segments, accessed on 01/10/2011.
- 16. Clowry GJ, Moss JA and Clough RL. J Anat. 2005; 207(4): 313-324.

How to cite this article: Ansari MS, Rahman N, Tandon R, Sharma N, Maheshwari TP, Ghaus F, Faruqi NA. Morphometric Analysis of Appendicular and Spinal Ventral Horn Growth -A Correlative Study in Human Foetuses. Ann. Int. Med. Den. Res. 2016;2(4):139-41.

Source of Support: Nil, Conflict of Interest: None declared

Annals of International Medical and Dental Research, Vol (2), Issue (4)